

1/10

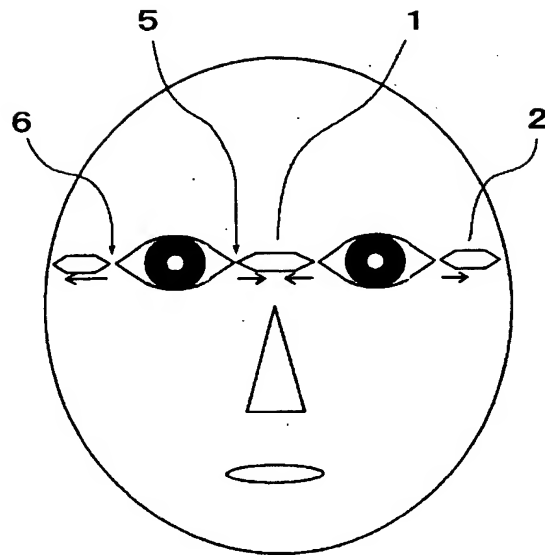

FIG. 1

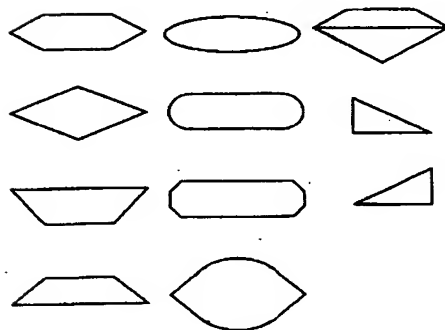

FIG. 2

2/10

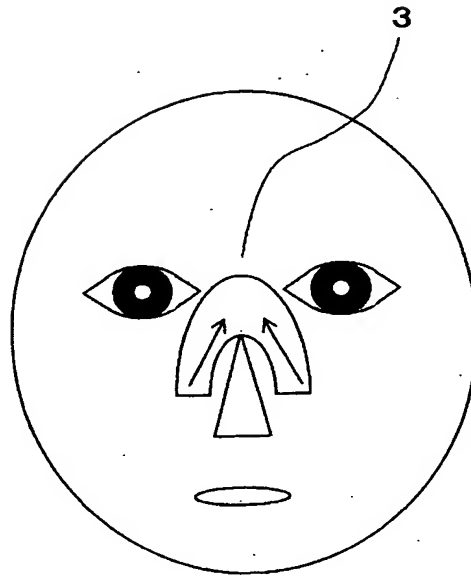

FIG. 3

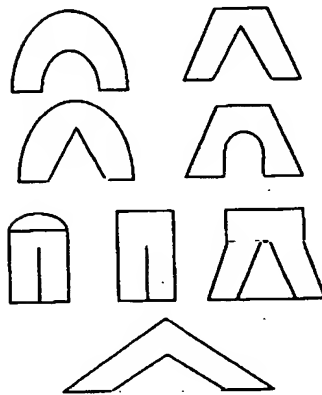

FIG. 4

3/10

FIG. 5

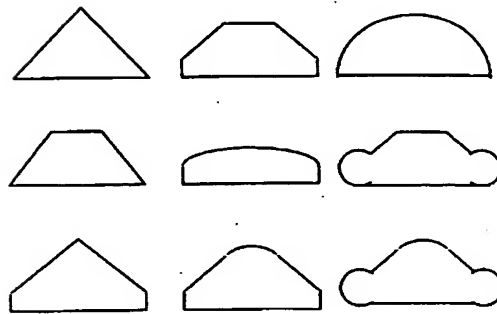

FIG. 6

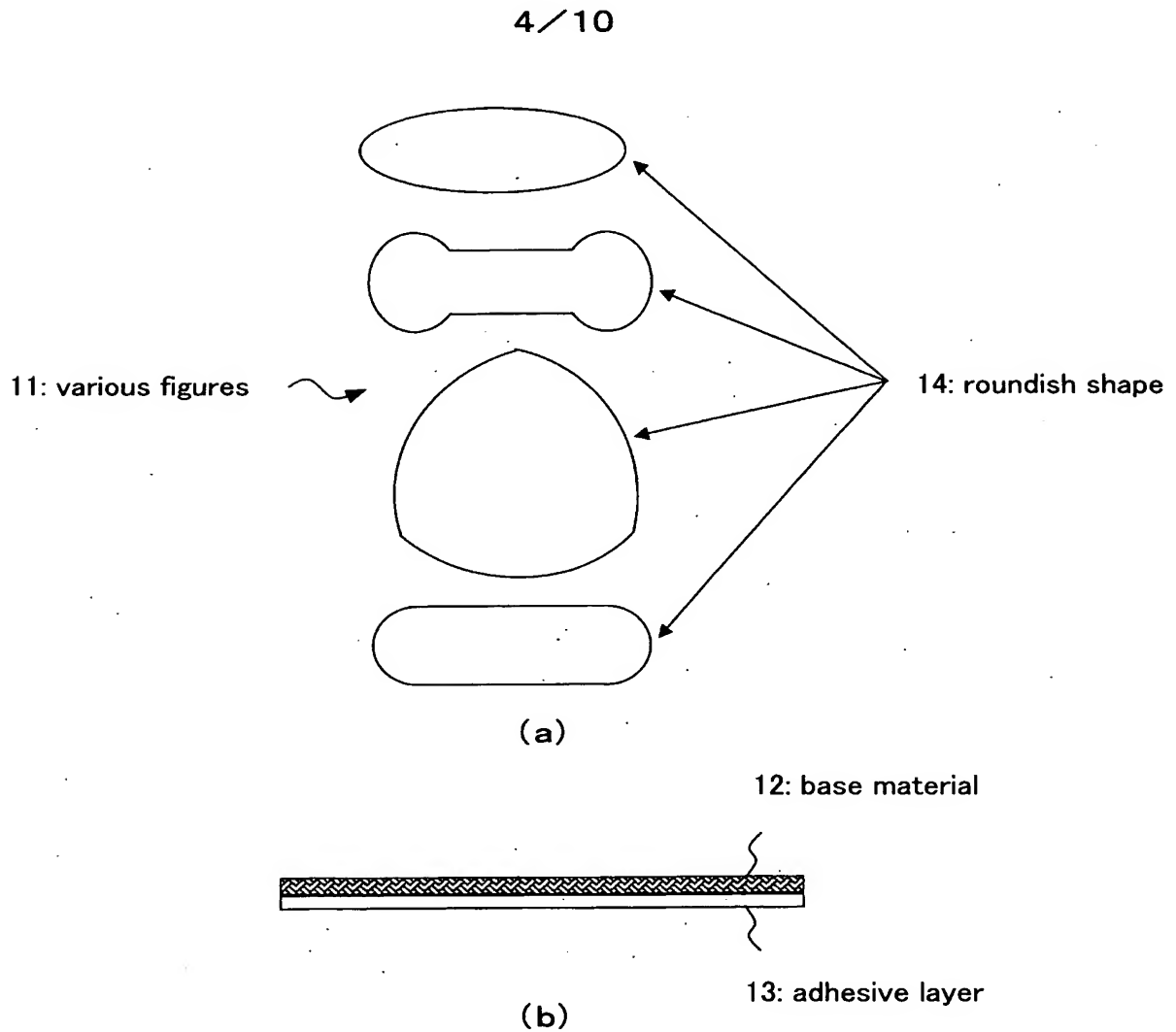

FIG.7

5/10

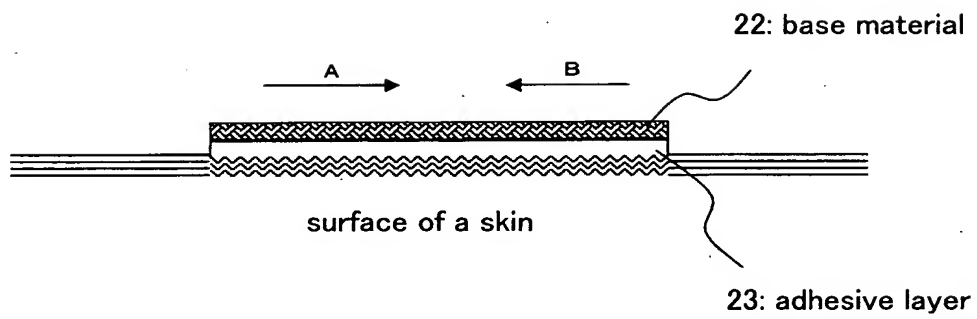

FIG.8

6/10

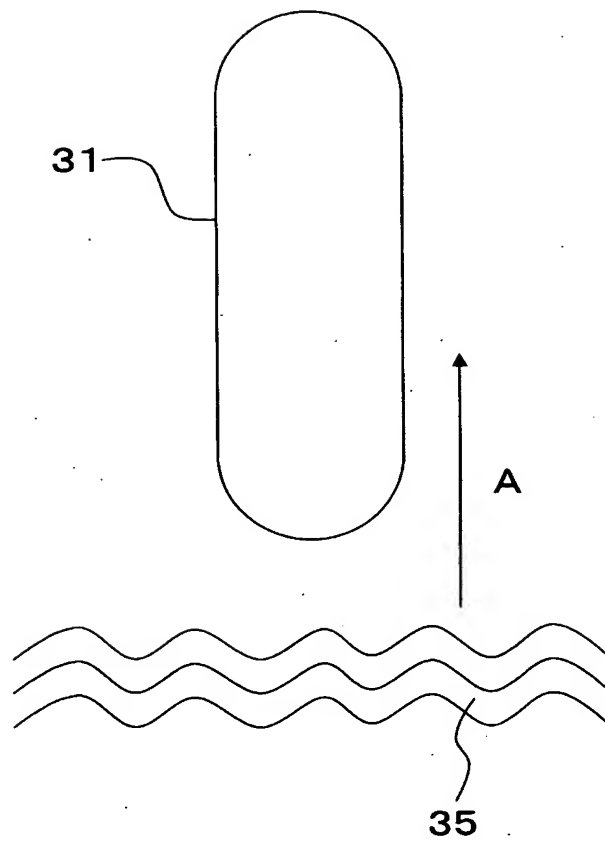

FIG.9

7/10

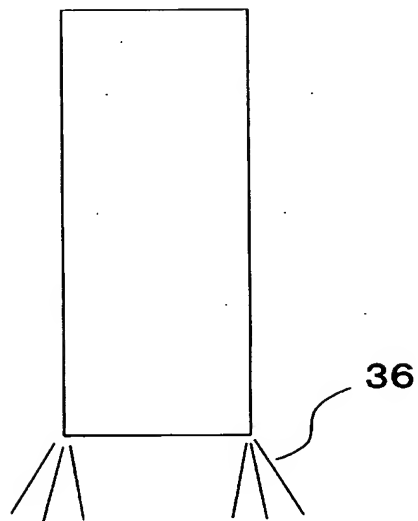

FIG. 10

8/10

FIG. 11

FIG. 12



9/10

FIG. 13

FIG. 14

10/10



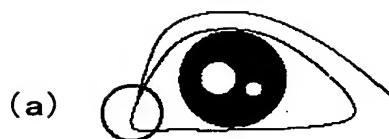

Status when the inner corner of an eye is covered by a Mongolian fold.



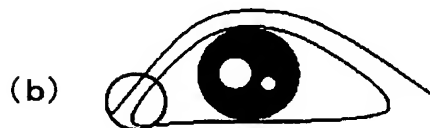

Status when edges of a double-edged eyelid stay in parallel up to the inner corner of the eye.

FIG.15